Lateral
condyle and
epicondyle



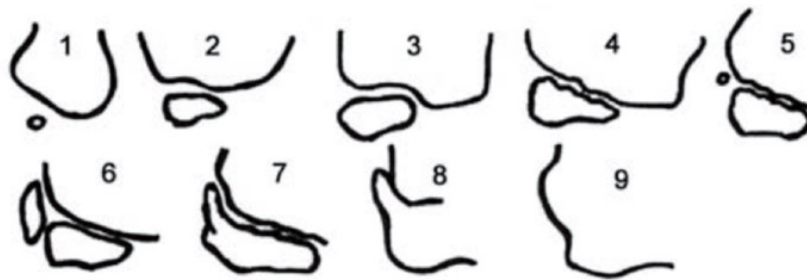

Trochlea



Olecranon
apophysis



Proximal radial
epiphysis

